

PATIENT NAME: PATIENT ID: SCAN ID: STUDY DATE: ORDER DATE: **Patient Name** 82345 October 1, 2000 April 22, 2022 Unknown KERNEL: **✓ STANDARD EMPHYSEMA SCALE** VALUE KEY FISSURE COMPLETENESS ≥90% >60% E Emphysema Fissure Integrity 89-80% 40-60% <80% <40%

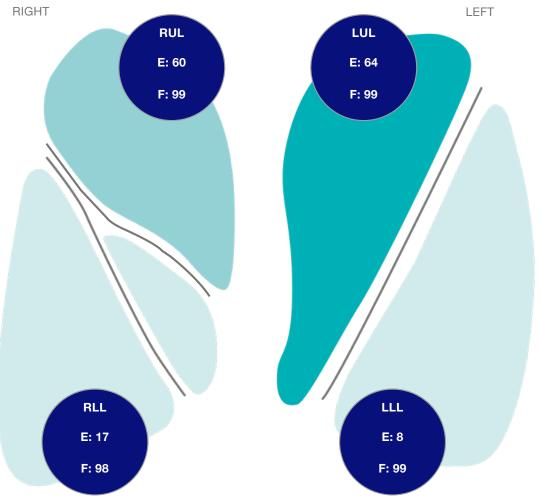

	RUL	RML	RLL	LUL	LLL
EMPHYSEMA (% -920 HU)	60	22	17	64	8
FISSURE COMPLETENESS	99	NA	98	99	99
EMPHYSEMA (% -950 HU)	40	4	5	44	2
VOLUME	1115	330	981	1456	686

Disclaimer: This report neither constitutes, nor replaces a radiological analysis. The medical and legal responsibility with respect to the diagnosis and choice of therapy remains solely with the responsible physician. Analysis by Imbio.



PATIENT NAME:

PATIENT ID:

SCAN ID:

STUDY DATE:

ORDER DATE:

Patient Name

82345

Unknown

October 1, 2000

April 22, 2022

KERNEL: **✓ STANDARD**

LUNG FISSURE VISUALIZATION

Complete Incomplete

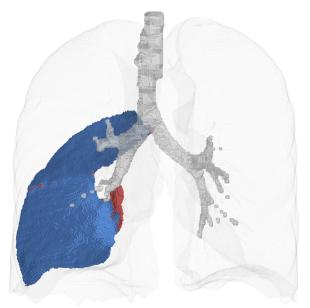

Right Oblique Fissure 98% Complete

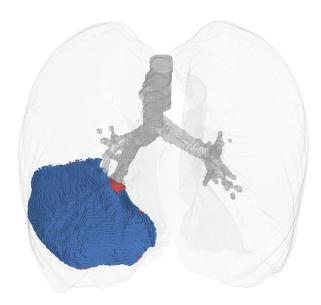

Right Horizontal Fissure 98% Complete

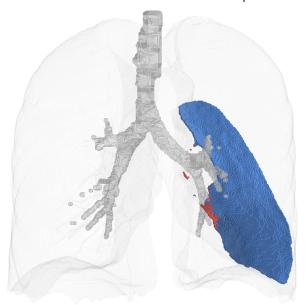

Left Oblique Fissure 99% Complete